

Fig. 1

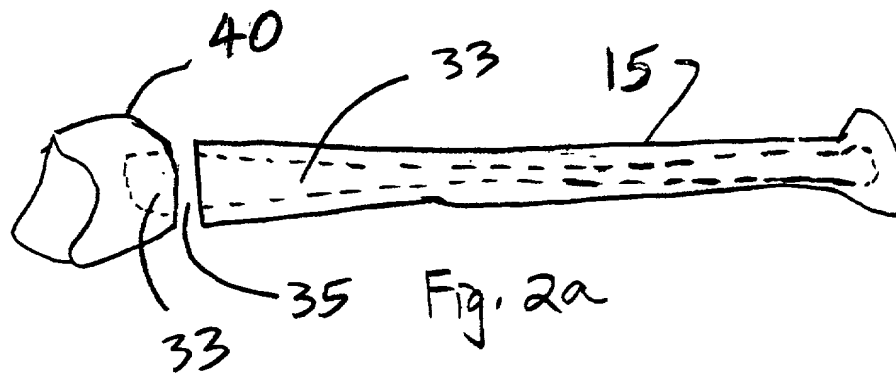

Fig. 2a

2014T20-246E/001

# GENERIC FRACTURE CLASSIFICATION

## DISTAL RADIUS

TYPE

(LAT) PATTERN (PA VIEW)

A  
EXTRA ARTICULAR



Fig. 2b

B  
MARGINAL

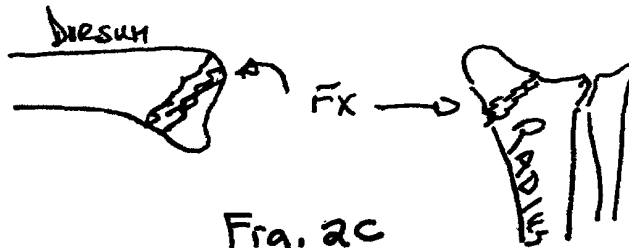

Fig. 2c

C  
INTRA ARTICULAR

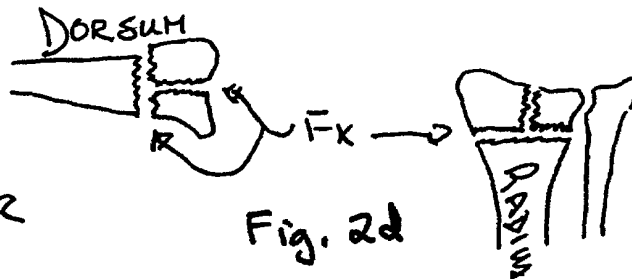

Fig. 2d

20112012-2462001



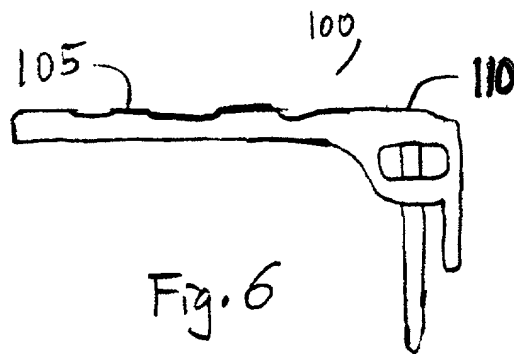

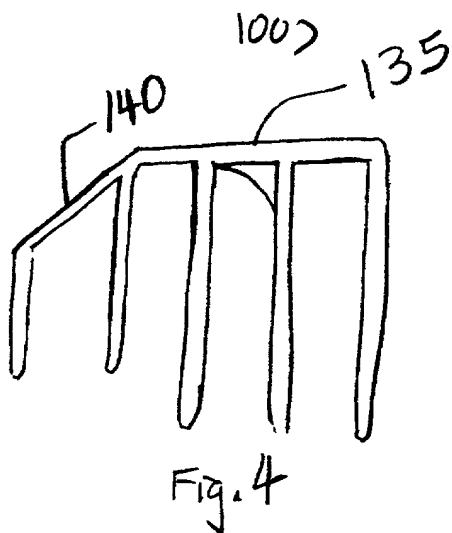

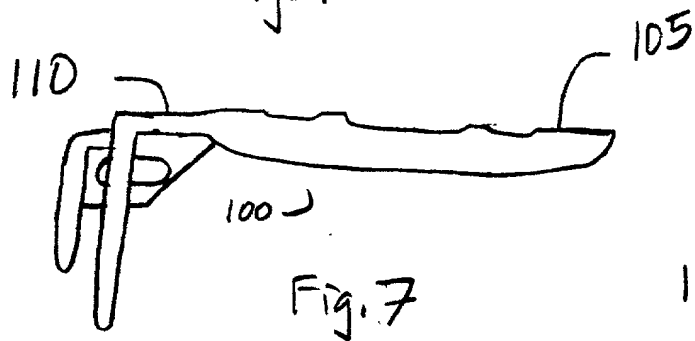

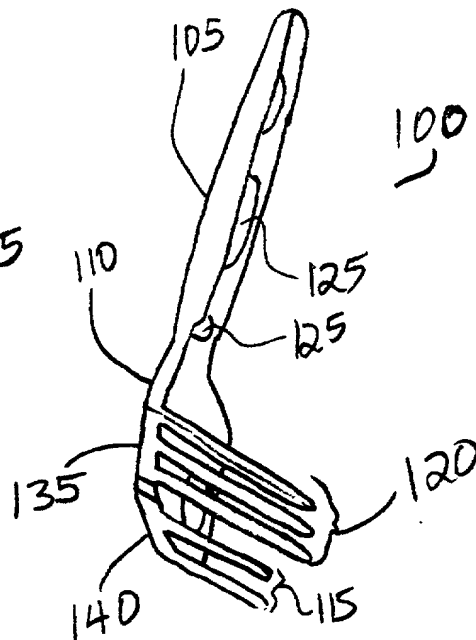

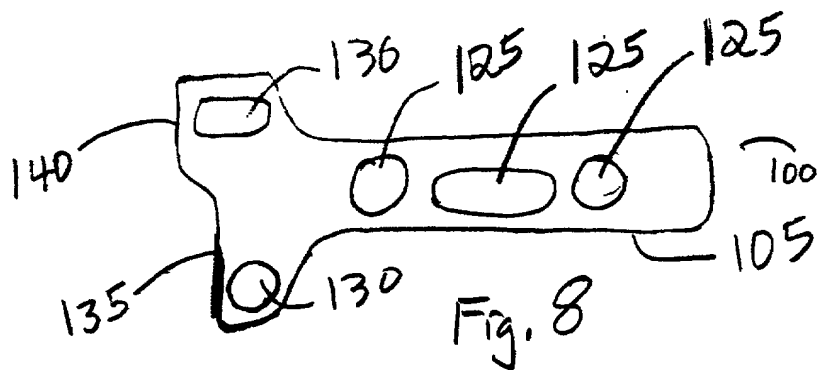

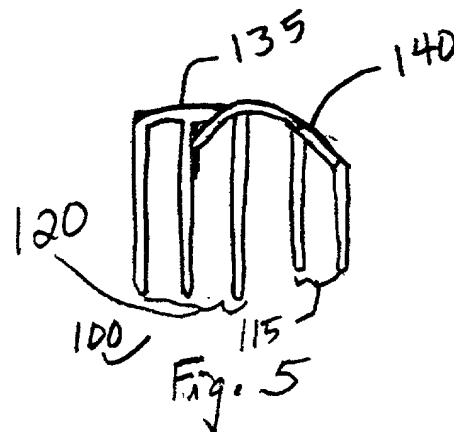

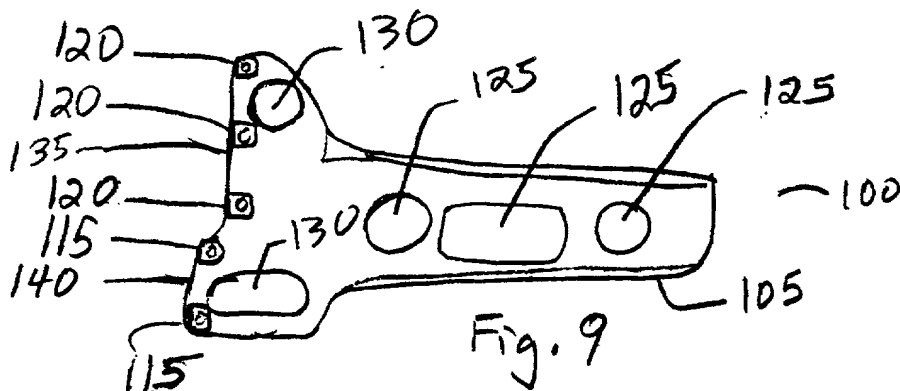

2014120\*24662001



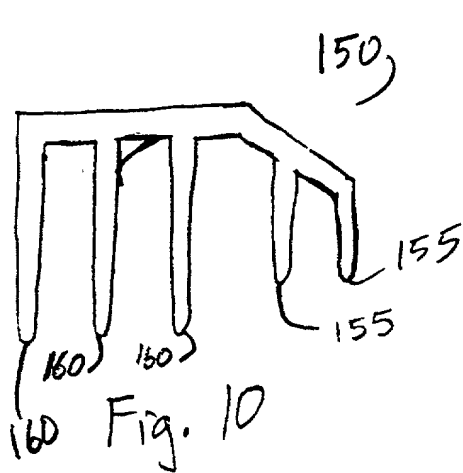

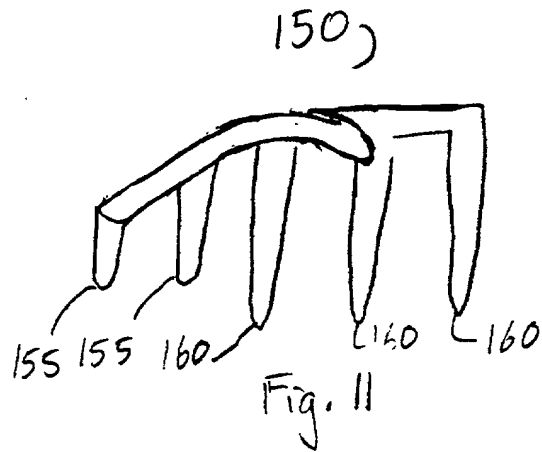

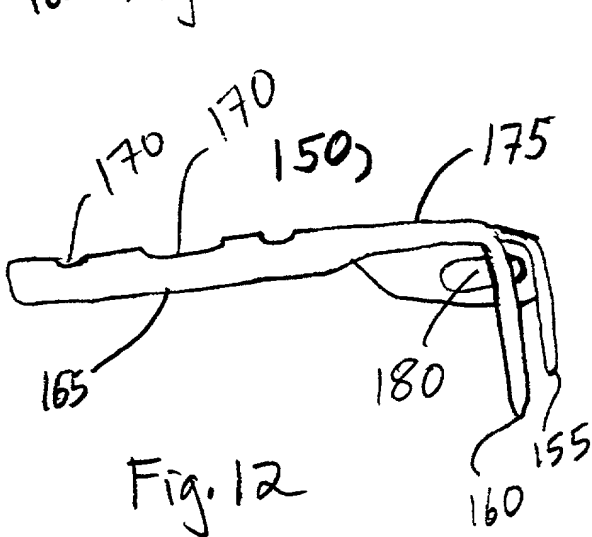

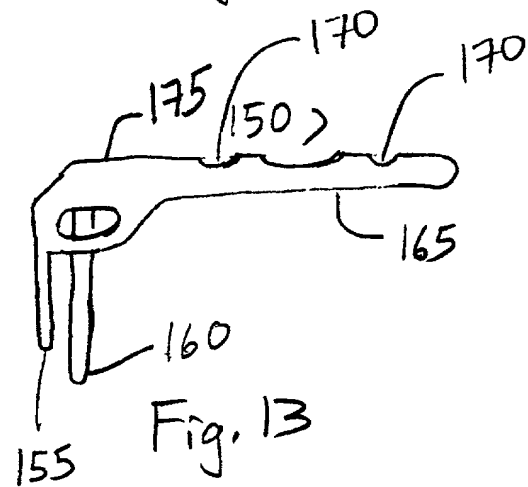

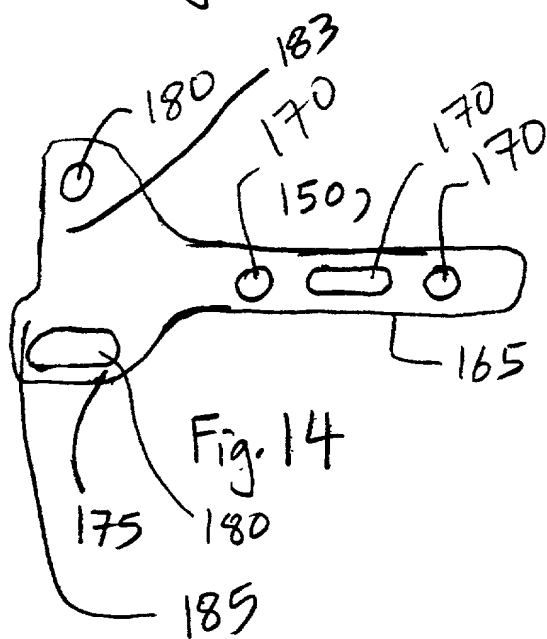

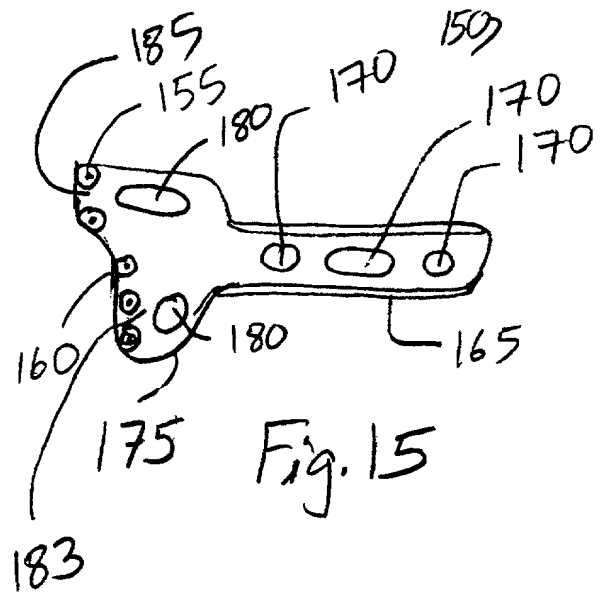

204129-246E-001



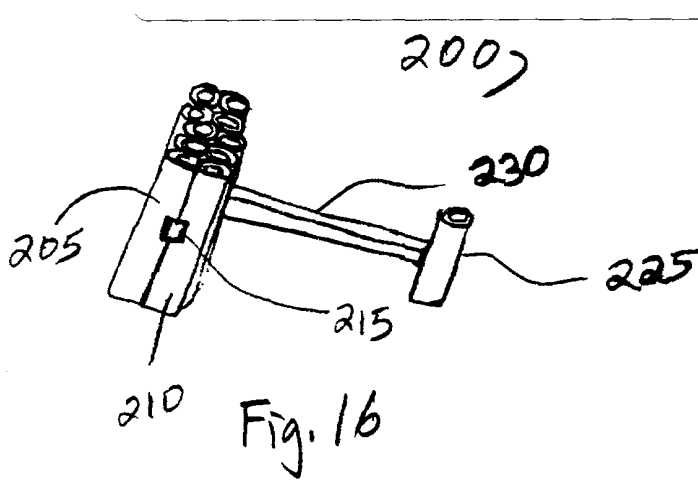

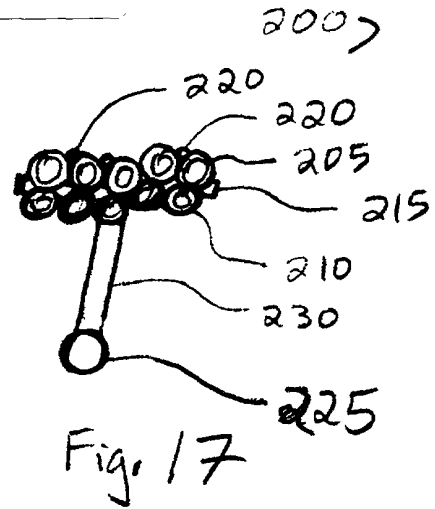

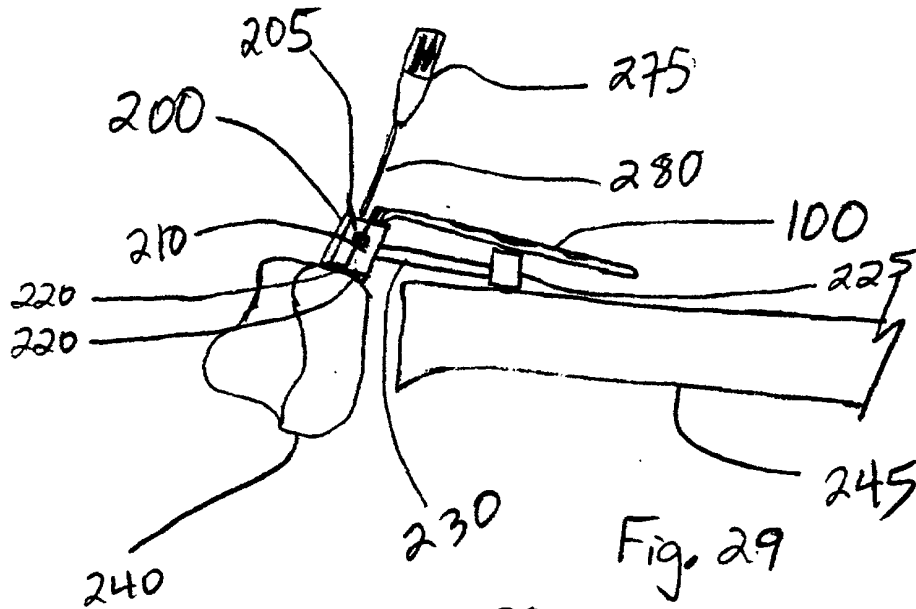

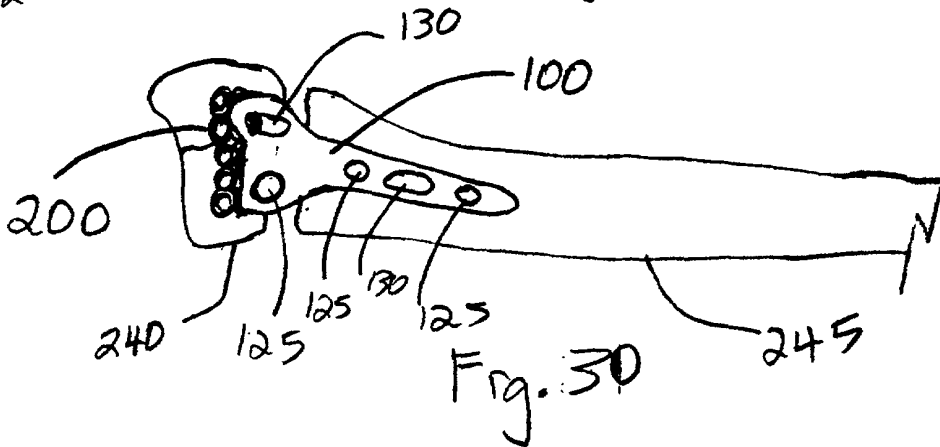

2044220-246E2001



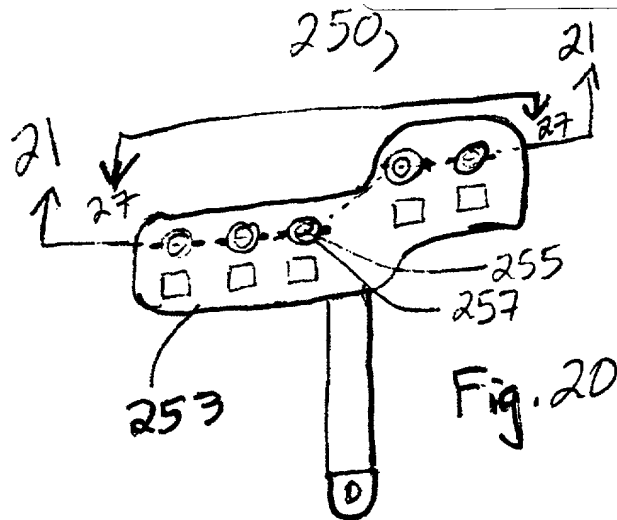

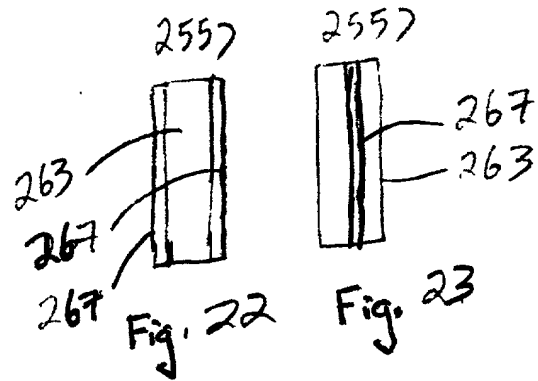

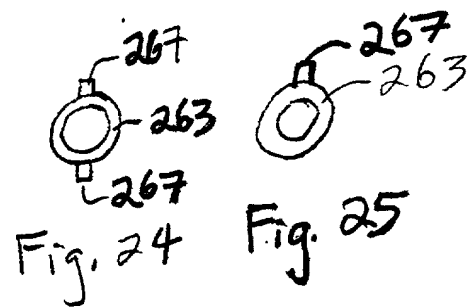

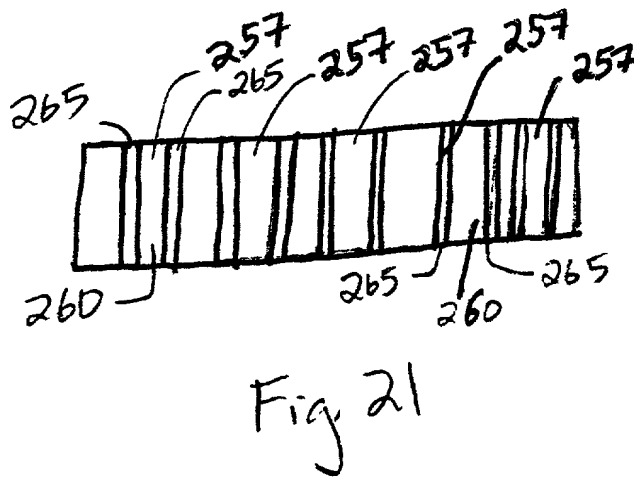

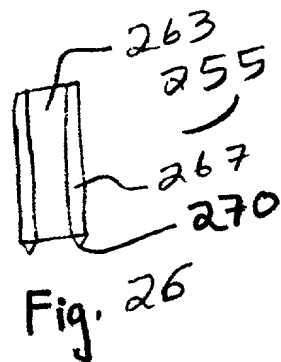

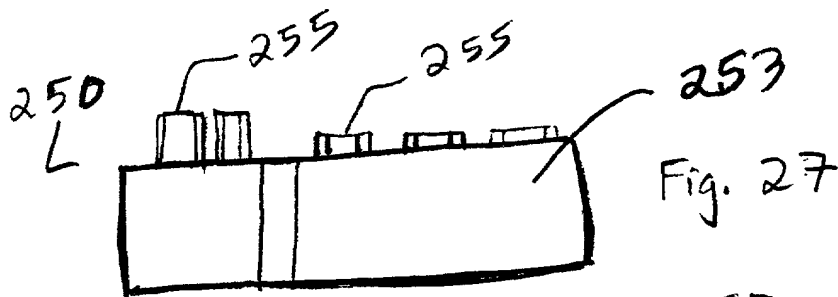

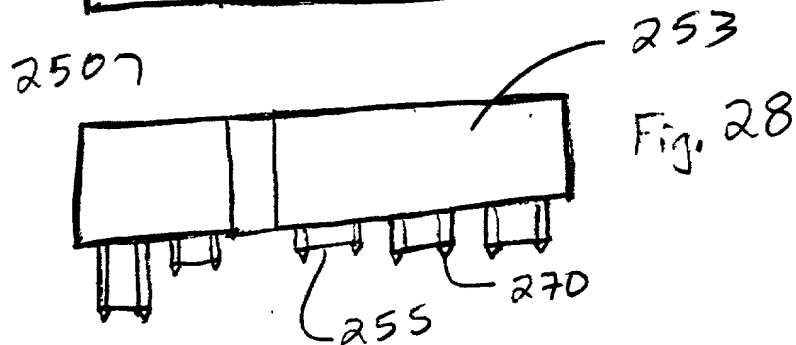

2044720-246E/001

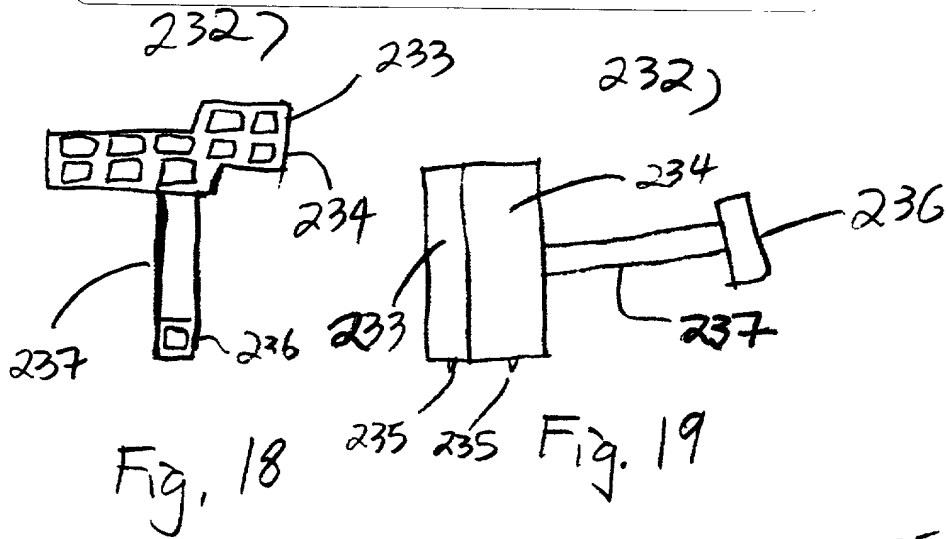

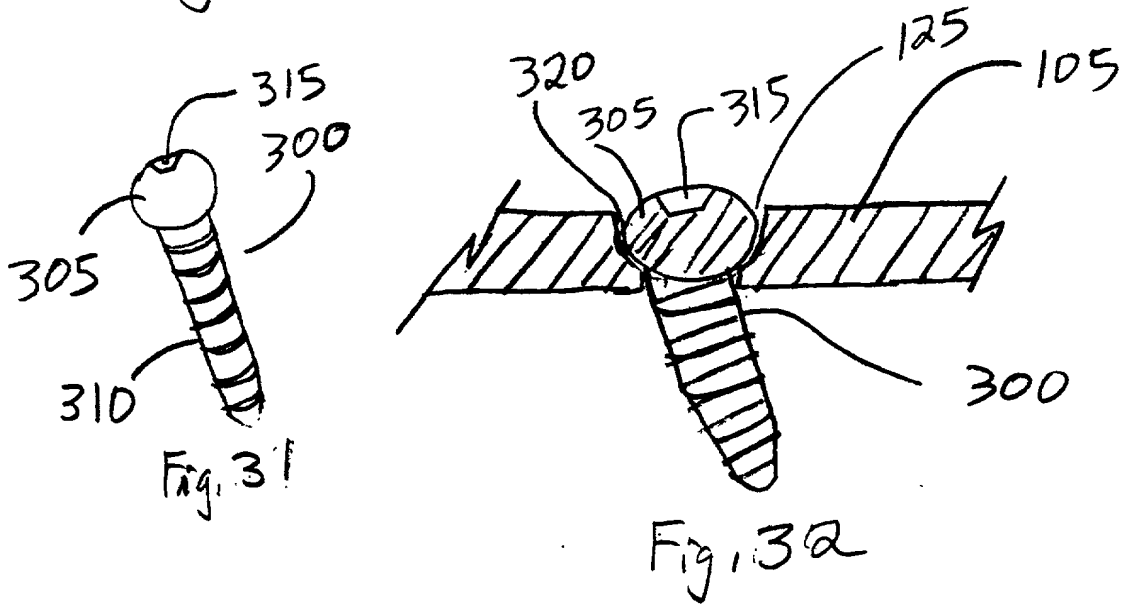

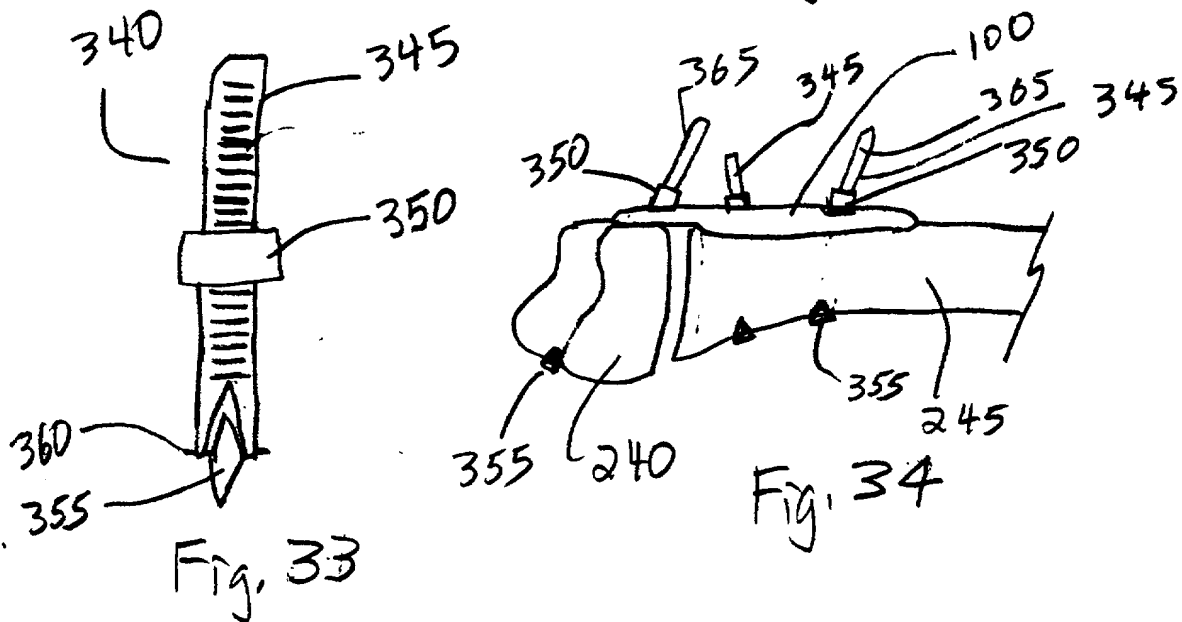

20170220-24662001



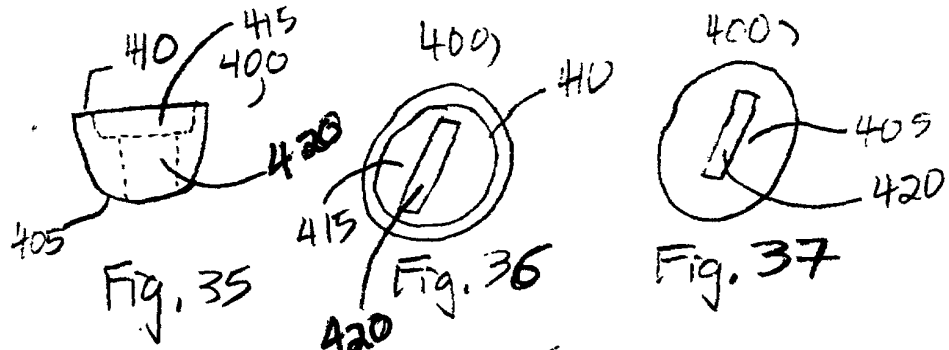

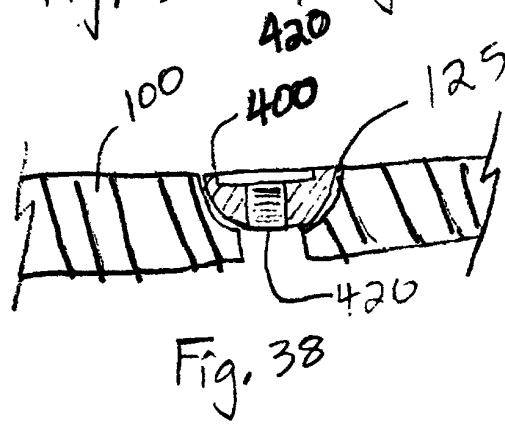

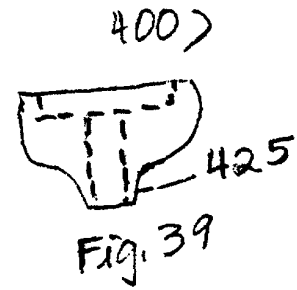

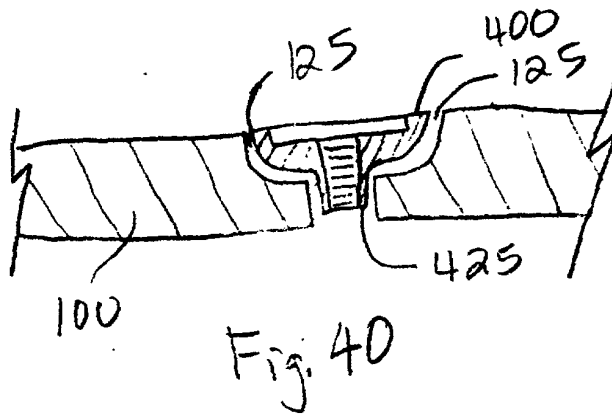

204720-246E-001





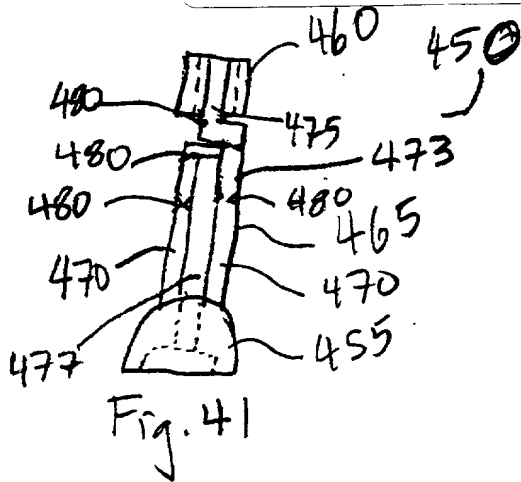

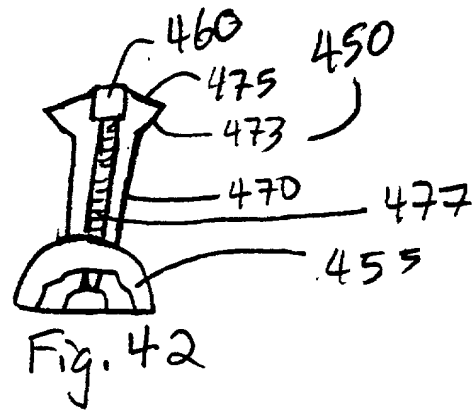

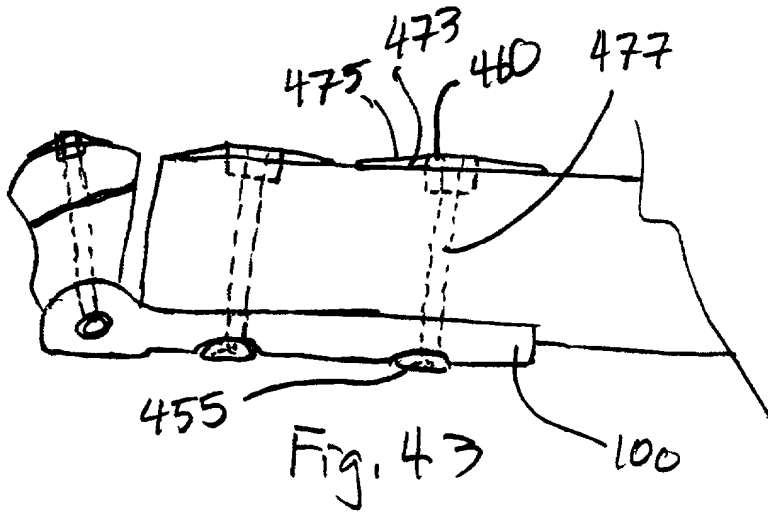

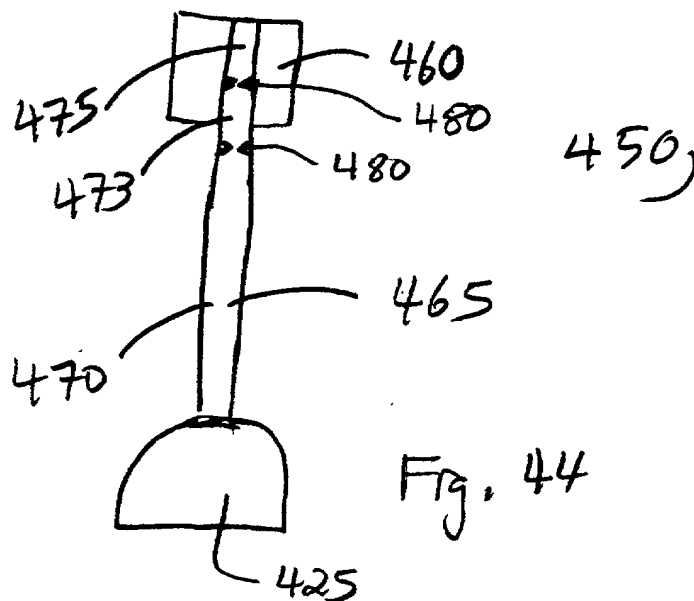

2017-20-246E2001

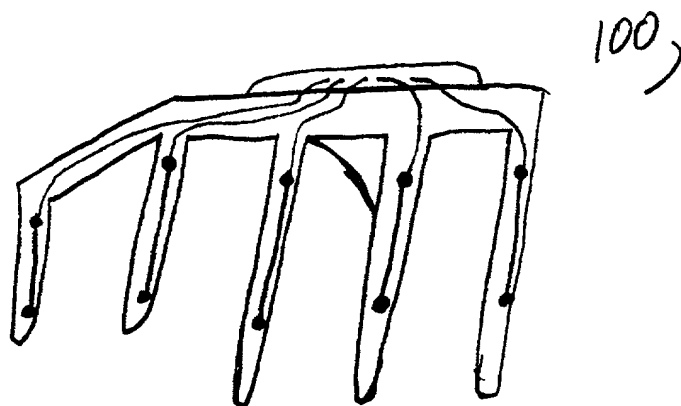

Fig. 45

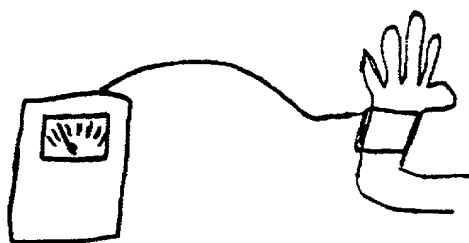

Fig. 46

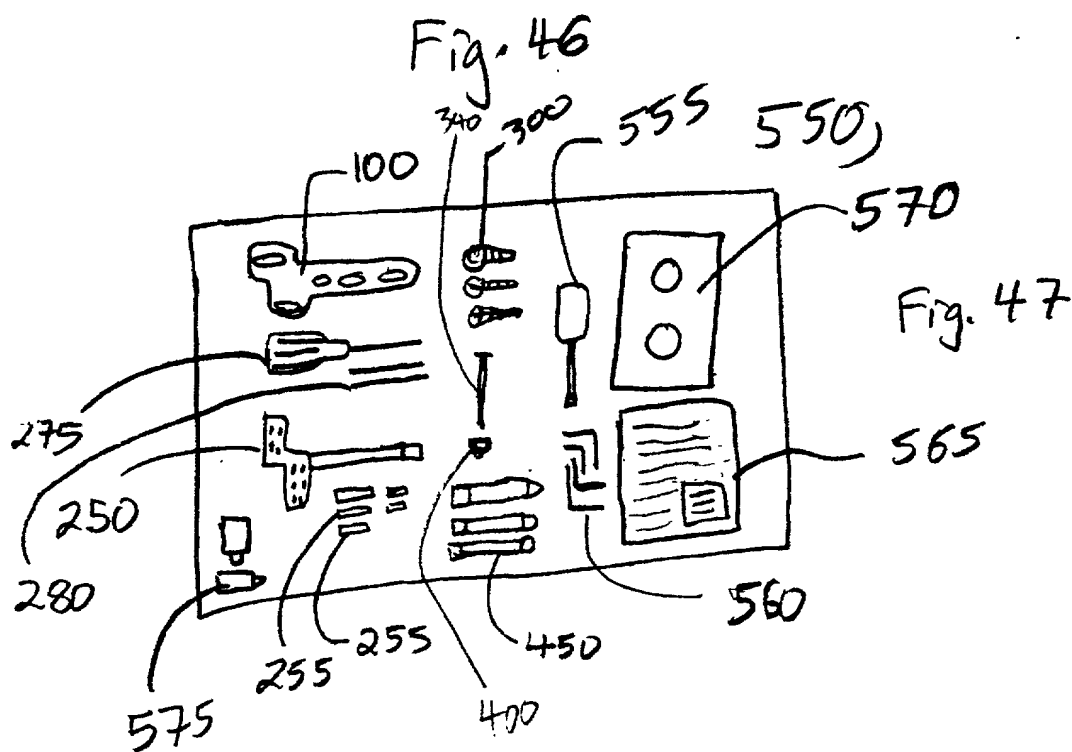

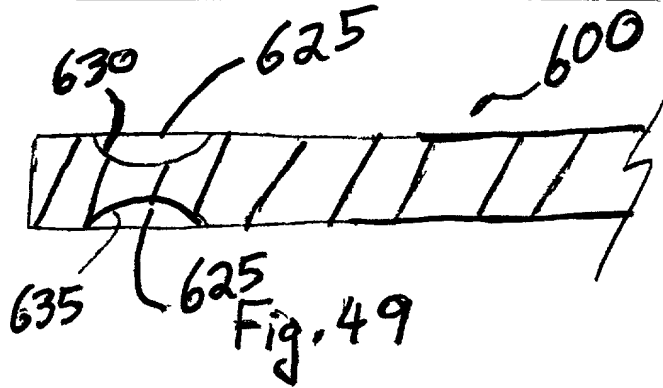

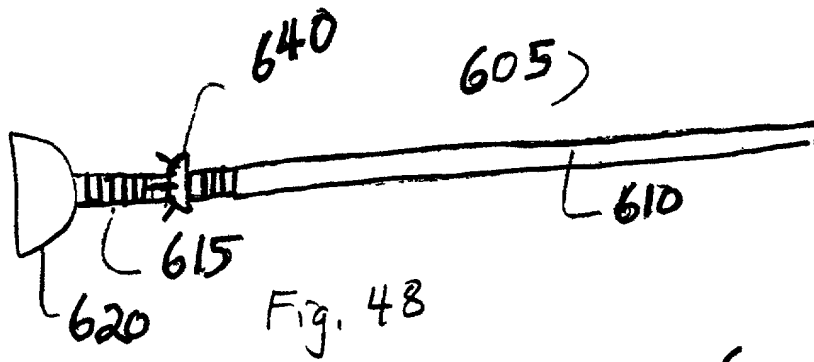

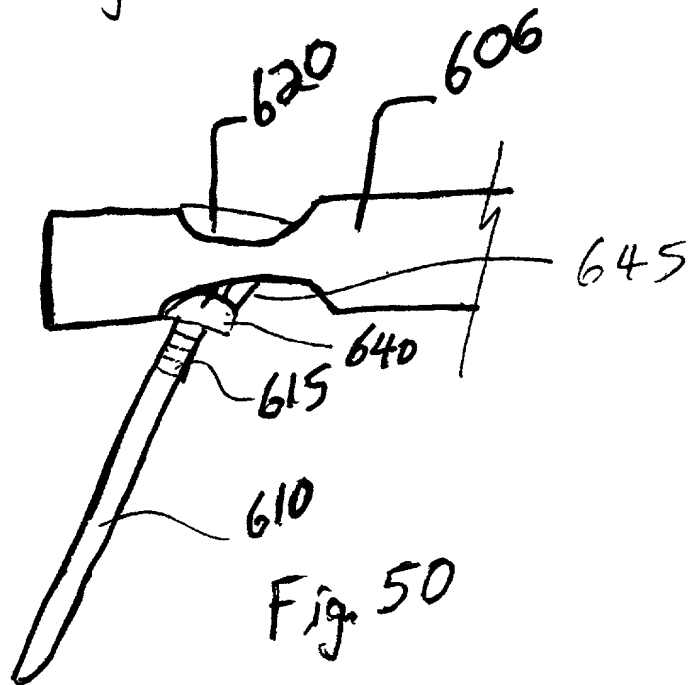

20141220 24462007



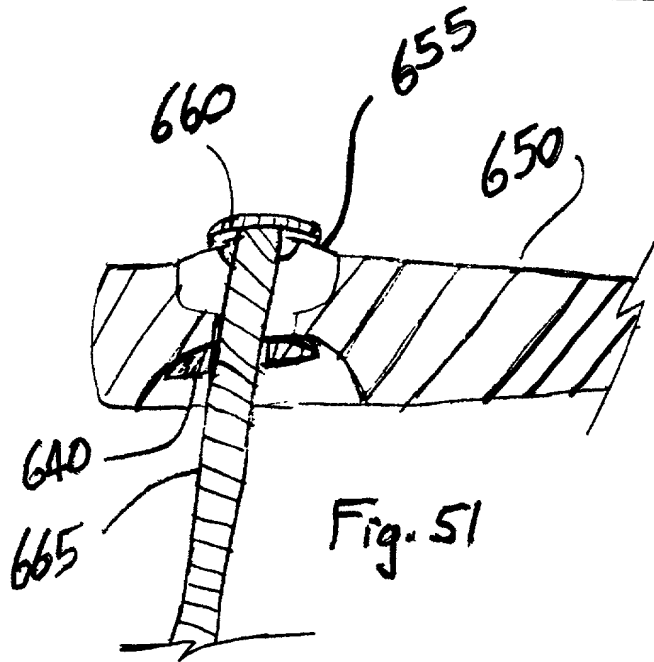

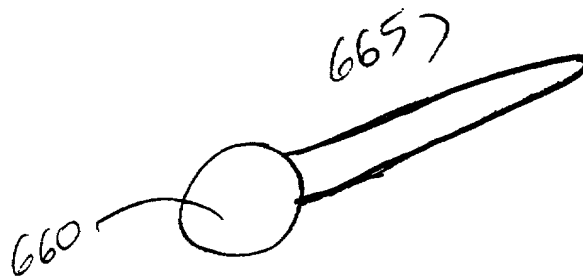

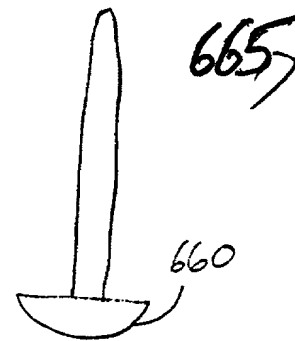

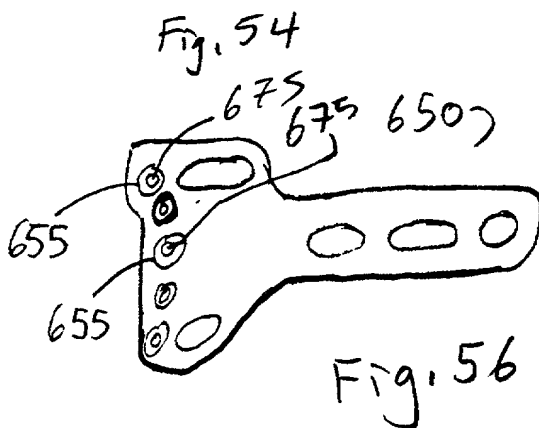

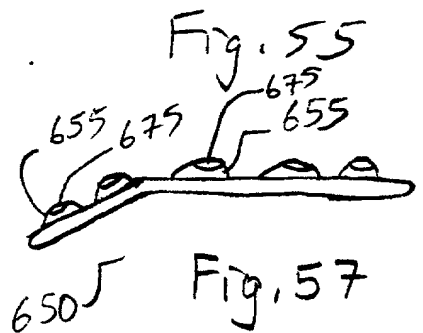

201120124662001



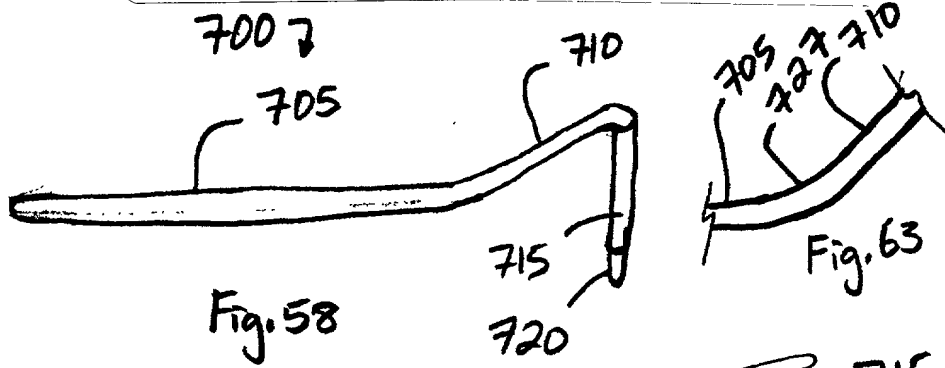

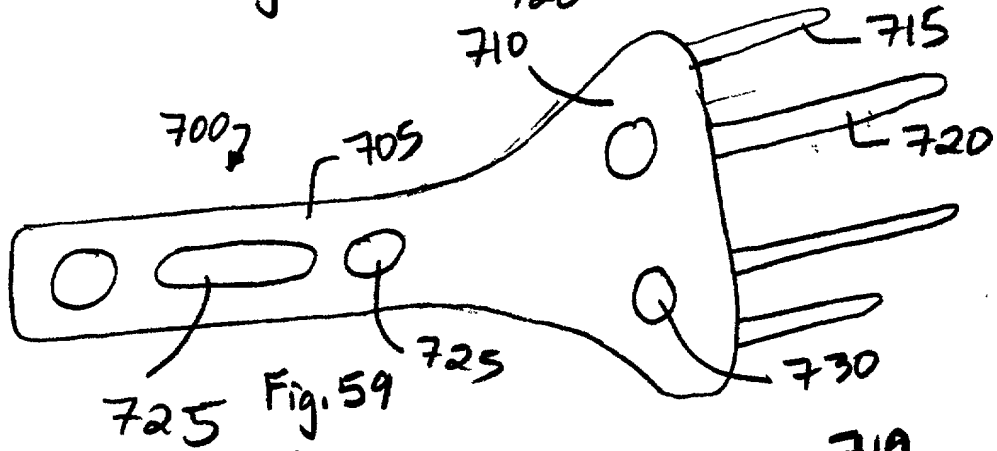

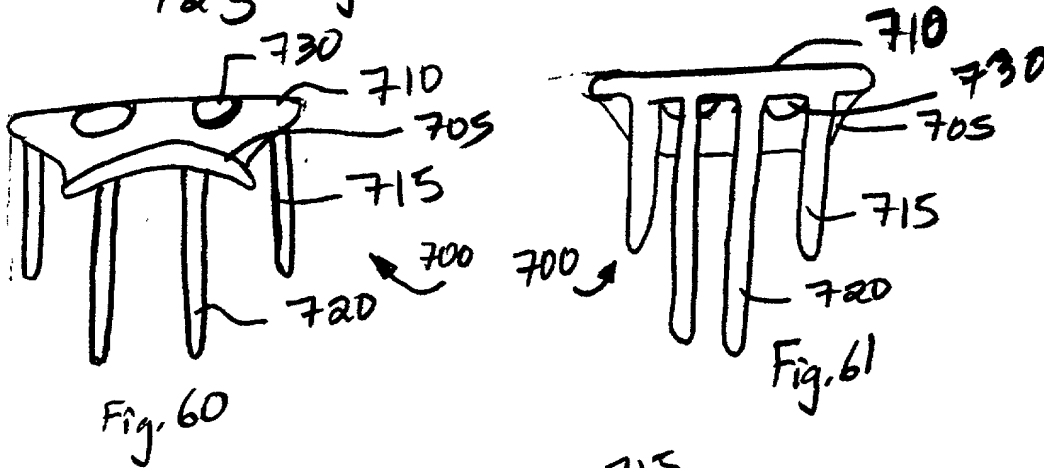

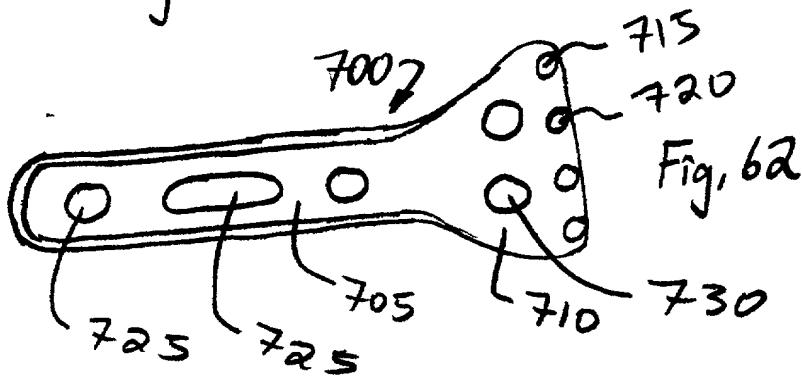

204720-2462001

2044290-246E-0001

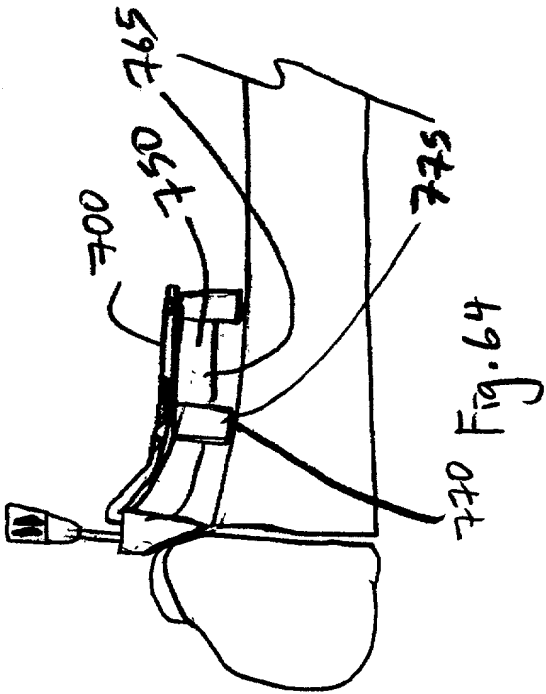

Fig. 64

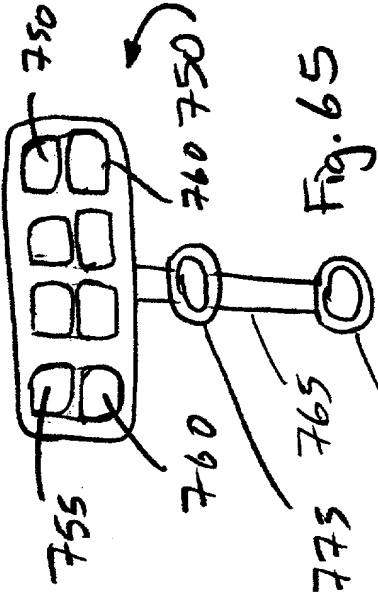

Fig. 65

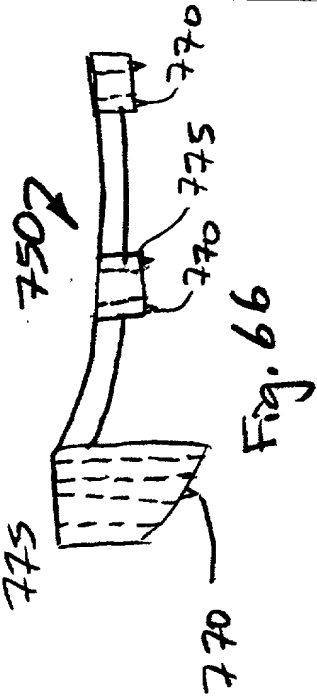

Fig. 66

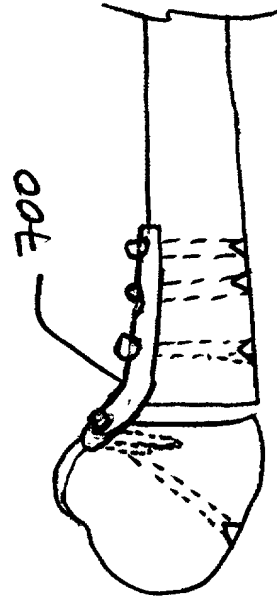

Fig. 67

